# **CASE REPORT**



## Recurrent Severe Hypoglycemia Secondary to Benign Phyllodes Tumor of the Breast: A Rare Case of Non-Islet Cell Tumor-induced Hypoglycemia (NICTH)

Hwee Ching Tee and Vijaya Mala Valayatham

Endocrinology Unit, Putrajaya Hospital, Malaysia

### Abstract

Non-islet cell tumor-induced hypoglycemia (NICTH) secondary to phyllodes tumor is extremely rare but potentially life threatening if not treated promptly. We report a case of a 46-year-old Indian female without underlying diabetes mellitus who presented with a large breast tumor and recurrent severe symptomatic hypoglycemia. Investigations supported the diagnosis of NICTH. The hypoglycemia only resolved after corticosteroids and mastectomy. This case highlights the importance of considering NICTH in the evaluation of patients with voluminous tumor and hypoglycemia.

Key words: hypoglycemia, insulin-like growth factor II, phyllodes tumor, mastectomy, corticosteroids

## INTRODUCTION

Phyllodes tumor is an uncommon fibroepithelial tumor that accounts for less than 1% of all breast neoplasms, with 54 to 64% classified as benign, 12 to 18% borderline and 18 to 35% malignant.<sup>1,2</sup> Non-islet cell tumor-induced hypoglycemia (NICTH) is also a rare but serious paraneoplastic syndrome in which a tumor secretes insulin-like growth factor II (IGF-II), causing hypoglycemia. Although the true incidence of NICTH is unclear, it is generally believed to be much less frequent than hypoglycemia from insulinomas. In most cases, NICTH occurs in patients with solid tumors of mesenchymal and epithelial origin, such as hepatocellular carcinoma, fibrosarcoma or mesothelioma.<sup>3</sup> Only a few cases of NICTH secondary to breast tumors, especially phyllodes tumors, have been previously reported. We present an interesting case of a patient with benign phyllodes tumor presenting with recurrent severe hypoglycemia which only resolved after corticosteroid therapy and mastectomy.

## CASE

A 46-year-old Indian female with a six-month history of a rapidly growing left breast mass presented with altered mental status for three days. She was observed to be less responsive and incoherent at times. There were no preceding autonomic symptoms or fever. She was on atenolol for underlying hypertension. She had no previous history of diabetes mellitus. There was no known use of any anti-diabetic medication, insulin or traditional medicine. There was no family history of malignancy.

Upon presentation, she was confused, afebrile and normotensive. She had a Glasgow Coma Scale (GCS) of E4V3M5 and a capillary glucose of 1.9 mmol/L. Her

ISSN 0857-1074 (Print) | eISSN 2308-118x (Online) Printed in the Philippines Copyright © 2021 by Tee et al. Received: April 13, 2021. Accepted: August 4, 2021. Published online first: September 7, 2021. https://doi.org/10.15605/jafes.036.02.16 GCS improved after intravenous infusion of 50 mL 50% dextrose, with a capillary glucose of 5.2 mmol/L. Physical examination revealed a large, firm and mobile left breast mass measuring 20 cm x 20 cm, with three ulcerated lesions and *peau d'orange* skin changes (Figure 1). There was no lymphadenopathy or hepatosplenomegaly.

Initial laboratory data showed severe hypoglycemia (random blood glucose 1.7 mmol/L) and hypokalemia (serum potassium 2.8 mmol/L). Otherwise, her full blood count, venous blood gas, and function tests of the kidney, liver and thyroid were normal. Random serum cortisol taken before initiation of hydrocortisone was inappropriately low (166 nmol/L) when her random blood

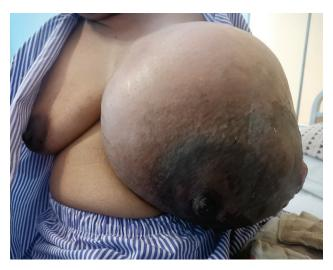

**Figure 1.** Physical findings showed a giant left breast mass measuring 20 cm × 20 cm in diameter with ulceration of the overlying skin.

Corresponding author: Hwee Ching Tee, MD General Physician/Endocrinology Trainee Endocrinology Unit, Putrajaya Hospital Jalan 9, Presint 7, 62250 Putrajaya, Malaysia Tel. No.: +603-83124200 Fax No.: +603-8880137 E-mail: hweeching\_718@yahoo.com ORCiD: https://orcid.org/0000-0002-1111-8229

#### Vol. 36 No. 2 November 2021

www.asean-endocrinejournal.org 223

This work is licensed under a Creative Commons Attribution-NonCommercial 4.0 International License (https://creativecommons.org/licenses/by-nc/4.0/).

glucose was 1.7 mmol/L. During the same hypoglycemic episode, the serum levels of insulin (<0.5 mU/mL) and C-peptide (35 pmol/L) were suppressed, suggesting that the hypoglycemia was not linked to either endogenous or exogenous hyper-insulinism. Plasma insulin-like growth factor I (IGF-I) (67.4 ng/mL, reference range 53 to 192 ng/ mL) and IGF-II (481 ng/mL, reference range 333 to 967 ng/ mL) were within normal, but the elevated IGF-II/IGF-I ratio (7:1, normal <3:1) supported the diagnosis of NICTH. Computed tomography (CT) of the brain, chest, abdomen and pelvis showed a large, heterogenous left breast mass with no obvious infiltration of the chest wall and no evidence of lymphadenopathy or metastasis. Bone scan was not done as the patient did not have bone pain and alkaline phosphatase level was normal.

During hospitalization, she experienced recurrent daily hypoglycemia, ranging from 1.7 to 3.2 mmol/L. This resulted in recurring confusion and seizures despite multiple 50% dextrose injections and continuous 20% dextrose infusion at 62.5 mL/hour. She also required large amount of potassium supplementation of up to 150 mmol/day to maintain a normal serum level. Intravenous hydrocortisone at 100 mg three times daily was started on day 3 of admission. This was subsequently converted to oral prednisolone 40 mg daily on day 5. After steroid initiation, she was able to achieve euglycemia, ranging from 4.5 to 7.1 mmol/L within two days, with concurrent continuous 5% dextrose infusion at 62.5 mL/hour. There were also resolution of confusion, seizure and hypokalemia. Core needle biopsy of the breast lesion showed spindle cell neoplasm. A simple mastectomy was then performed to remove the tumor. On cut section, the 6.3 kg mastectomy specimen showed a well-circumscribed tumor measuring 30 cm x 24 cm x 14 cm with a 2 cm clear resection margin. The tumor contained abundant stromal and epithelial components. The hypercellular stroma was composed of spindle-shaped cells with mild nuclear atypia. Mild epithelial hyperplasia and a few cystically dilated ducts were also seen. There was no evidence of malignancy. Hormone receptor tests were positive for both estrogen and progesterone. All these histological features were consistent with a benign phyllodes tumor (Figure 2).

Infusion with 5% dextrose was continued in the immediate postoperative period until the patient was able to tolerate oral intake. There were no more hypoglycemic episodes subsequently. Prednisolone was converted to hydrocortisone replacement dose in view of possible adrenal insufficiency. After one week, a short Synacthen<sup>®</sup> test showed adequate cortisol response (baseline, 197 nmol/L; after 30 minutes, 544 nmol/L; after 60 minutes, 587 nmol/L) prompting discontinuation of hydrocortisone. There has been no recurrence of hypoglycemia, confusion or seizure during the subsequent four-month follow-up.

## DISCUSSION

Fourteen cases of phyllodes tumor of the breast with NICTH have been described in literature, with only

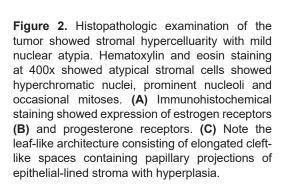

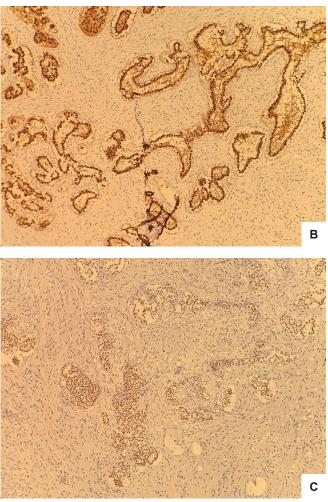

www.asean-endocrinejournal.org

Table 1. Summary of 14 cases o	phyllodes tumor of the breast with NICT	H reported from 1983 to 2021

Authors	Year	Tumor size (cm)	Tumor weight (kg)	Histological subtypes	Serum potassium	Serum IGF-II	Serum IGF-I	IGF-II: IGF-I ratio	Big IGF-IIª	Tissue
Li et al⁴	1983	28	4.2	Benign	Low	High	NA	NA	NA	NA
Tanaka et al⁵	1986	25	4.0	Malignant	NA	NA	NA	NA	NA	NA
Bleau et al <sup>6</sup>	1991	NA	6.0	NA	NA	Normal	NA	NA	NA	Expression of IGF-II <sup>b</sup>
Ishido et al <sup>7</sup>	1992	NA	3.0	Benign	NA	High	NA	NA	NA	NA
Miura et al <sup>8</sup>	1992	26	3.1	NA	NA	Normal	NA	NA	NA	NA
Katoka et al <sup>9</sup>	1998	35	9.0	Malignant	Normal	Low	Normal	2.0	NA	Expression of IGF-II <sup>b</sup>
Bujanda et al <sup>10</sup>	2007	33	10.0	Malignant	NA	NA	Low	NA	High	NA
Hino et al <sup>11</sup>	2008	25	4.2	Benign	Low	Normal	Normal	5.7	High	NA
Renard et al <sup>12</sup>	2012	27	5.8	Malignant	Low	NA	Low	NA	High	High IGF-II mRNA
Argawal et al <sup>13</sup>	2012	34	NA	Benign	NA	NA	NA	NA	NA	NA
Pacioles et al <sup>14</sup>	2014	29	NA	Malignant	Low	Normal	Low	16.9	NA	NA
Saito et al <sup>15</sup>	2016	25	5.0	Borderline	Low	High	Normal	6.3	NA	High IGF-II in tissue extract
Hikichi et al <sup>16</sup>	2018	27	4.5	Borderline	Normal	NA	NA	NA	High	Expression of IGF-II <sup>b</sup> High big IGF-II in tissue extract
Zhao et al <sup>17</sup>	2021	20	NA	Borderline	NA	NA	NA	NA	NA	Expression of IGF-II <sup>b</sup>

<sup>a</sup> Big IGF-II measurement was done by western immunoblotting of the serum with identification of abnormal IGF-II peptide in excess in its precursor form, pro-IGF-II or big IGF-II (10-20 kDa)

<sup>b</sup> Expression of IGF-II was demonstrated by immunohistochemical examination of frozen sections of the tumor

IGF, insulin-like growth factor; NA, not available; mRNA, messenger ribonucleuc acid

four being benign (Table 1).4-17 Our patient had a similar presentation of a large breast mass compared to previous case reports, describing sizes from 23 to 35 cm in maximal diameter. The median size at diagnosis of phyllodes tumors without NICTH seems considerably smaller (3 cm) compared to those with NICTH, supporting the idea that a large tumor size is necessary to reach a sufficient level of IGF-II secretion to promote hypoglycemia.<sup>18</sup> Similar to findings in insulinoma, hypoglycemia associated with an IGF-II-producing tumor typically presents in the fasting state. Neuroglycopenic symptoms are more commonly seen than autonomic symptoms as in our patient, due to repeated hypoglycemic events and insidious progression. Hypokalemia, frequently observed in NICTH, is attributed to the insulin-like activity of IGF-II, which acutely decreases serum potassium by moving extracellular potassium into cells.19

The cause of NICTH is the overproduction of IGF-II or incompletely processed IGF-II from tumor cells. This immature form of IGF-II precursor, also known as highmolecular-weight or big IGF-II (10 to 20 kDa fraction), has higher bioactivity than mature IGF-II (7.5 kDa fraction).<sup>4,20</sup> IGF-II binds to insulin receptor isoform (IR)-A with a higher affinity, about 35 to 40% that of insulin. In contrast, IGF-II binds with IR-B with an affinity of roughly 5% that of insulin.<sup>4</sup> With markedly elevated IGF-II levels and higher bioavailability of big IGF-II found in NICTH, hypoglycemia can occur via activation of insulin receptors. This results to inhibition of hepatic glycogenolysis and gluconeogenesis as well as lipolysis in adipose tissue.

IGF-II levels may or may not be elevated in NICTH. Even if IGF-II levels are normal, IGF-I levels are usually less than 100 ng/mL.<sup>20</sup> This is due to suppression of growth hormone at the level of the pituitary gland by negative feedback mechanisms, leading to suppressed IGF-I levels. While elevated big IGF-II is helpful in diagnosing NICTH, testing is not always readily available.

A clinical review by Bodnar et al., recommended that the diagnosis of NICTH can be established by fulfilling the following criteria: (1) hypoglycemia fulfilling Whipple's

triad; (2) low insulin/pro-insulin/C-peptide levels; (3) rapid response to glucocorticoid therapy; (4) IGF-I level less than 100 ng/mL, normal/high IGF-II, IGF-II:IGF-I ratio more than 3 (if feasible, measurement of high molecular weight IGF-II); and (5) identification of culprit tumor.<sup>20</sup>

Our patient fulfilled all these criteria for the diagnosis of NICTH. While an IGF-II:IGF-I ratio more than 10 is frequently found in NICTH, the biggest series of NICTH patients (n=44) showed that 7 out of 13 patients with NICTH without big IGF-II had IGF-II:IGF-I ratios between 3 and 10. The IGF-II:IGF-I ratio is higher in patients with big IGF-II, ranging from 16.4 to 64.2, and lower in normal subjects  $(3.0 \pm 0.2)$ .<sup>21</sup>

Two cases of phyllodes tumor with NICTH reported normal IGF-II levels with elevated IGF-II:IGF-I ratios (5.7 and 16.9, respectively).<sup>11,14</sup> As phyllodes tumors arise principally from mammary fibroblast and epithelial cells known to produce high amounts of IGF, overexpression of IGF-II within the tumor cells had also been observed in four previous case reports of NICTH mainly related to borderline or malignant phyllodes tumor.<sup>6,9,16,17</sup>

Our patient's serum cortisol was inappropriately low during hypoglycemia. A subsequent short Synacthen<sup>®</sup> test excluded the possibility of hypocortisolism. Repeated hypoglycemia induces attenuation of counter-regulatory hormonal responses to hypoglycemia in patients with insulinomas or in patients with diabetes on intensive insulin therapy. Hence, low plasma cortisol during hypoglycemia is not sufficient evidence of cortisol deficiency.<sup>22</sup> There is a possibility that the same mechanism, specifically a shift in glycemic thresholds for cortisol release in response to lower plasma glucose concentrations, may occur in some patients with IGF-II-producing NICTH.

Complete resection of the IGF-producing tumor is the most effective treatment for NICTH. However, if surgery cannot be readily performed, management of hypoglycemia may include increasing caloric intake, infusion of intravenous glucose and administration of glucocorticoids. Glucocorticoids can prevent hypoglycemia through several mechanisms, including augmentation of hepatic gluconeogenesis, inhibition of peripheral glucose uptake, mobilization of amino acids from extrahepatic sites, stimulation of lipolysis with fatty acid release from adipose tissue and reduction in IGF-II levels.<sup>3</sup> In our patient, the operation was put on hold while waiting for the CT scan and Tru-cut biopsy results. Systemic steroid was started in view of recurrent severe hypoglycemia despite intravenous glucose.

There are some limitations in our case report. We were not able to perform of serum pro-IGF-II measurement and immunohistochemical analysis to search for IGF-II in the tumor tissue as these tests are commercially unavailable. However, we showed that suppressed insulin and C-peptide levels with elevated IGF-II/IGF-I ratio are sufficient to support the diagnosis of NICTH. The excellent response with resolution of hypoglycemia from glucocorticoids and tumor removal further supports the diagnosis.

## CONCLUSION

Despite its rarity, NICTH must be considered in any patient with a large phyllodes tumor and hypoglycemia. Early recognition of symptoms of hypoglycemia is essential in those patients to avoid irreversible neurological sequelae. Whenever possible, excision of the tumor must be attempted. Glucocorticoids can be given to aid hypoglycemia if surgery may not be done immediately.

#### **Ethical Considerations**

Patient consent was obtained before submission of the manuscript.

#### Statement of Authorship

All authors certified fulfillment of ICMJE authorship criteria.

#### Author Disclosure

The authors declared no conflict of interest.

## **Funding Source**

None.

#### References

- Hassouna JB, Damak T, Gamoudi A, et al. Phyllodes tumors of the breast: A case series of 106 patients. Am J Surg. 2006;192(2):141-7. PMID: 16860620. https://doi.org/ 10.1016/j.amjsurg.2006.04.007.
   Reinfuss M, Mituś J, Duda K, Stelmach A, Ryś J, Smolak K. The
- Reinfuss M, Mituś J, Duda K, Stelmach A, Ryś J, Smolak K. The treatment and prognosis of patients with phyllodes tumor of the breast: An analysis of 170 cases. Cancer. 1996;77(5):910-6. PMID: 8608483. https://doi.org/10.1002/(sici)1097-0142(19960301)77:5<910::aidcncr16>3.0.co;2-6.
- Dynkevich Y, Rother KI, Whitford I, et al. Tumors, IGF-2, and hypoglycemia: Insights from the clinic, the laboratory, and the historical archive. Endocr Rev. 2013;34(6):798-826. PMID: 23671155. https://doi.org/10.1210/er.2012-1033.
- Li TC, Reed CE, Stubenbord WT Jr, et al. Surgical cure of hypoglycemia associated with cystosarcoma phyllodes and elevated nonsuppressible insulin-like protein. Am J Med. 1983;74(6):1080-4. PMID: 6305192. https://doi.org/10.1016/0002-9343(83)90823-9.

- Tanaka S, Muramoto Y, Sakae K, Sato E. Giant malignant phyllodes tumor of the breast with hypoglycemia and left hemiplegia: Report of a case. Nippon Byori Gakkai Kaishi. 1986;75:481-2 (in Japanese).
- a case. Nippon Byori Gakkai Kaishi. 1986;75:481-2 (in Japanese).
  Bleau B, Vlahos W, Guyga H. High molecular weight insulinlike growth factor-II (HMW IGF-II) associated with fasting hypoglycemia and a phyllodes tumor of the breast. Clin Invest Med. 1991;14(Suppl):36 (abstract).
- Ishido H, Kitaoka M, Uchigata M, Kaji M, Maeda M, Nagayama T. A case of phyllodes tumor of the breast producing IGF-II. Nippon Naibunpitsu Gakkai Zashi. 1992;68:825 (abstract) (in Japanese).
- Miura K, Noma M, Ishikawa K, Katayama S. Giant breast tumor (cystosarcoma phyllodes) associated with unconsciousness by persistent hypoglycemia: Report of an autopsied case. Iryou. 1992;46:179 (abstract) (in Japanese).
- Kataoka T, Haruta R, Goto T, et al. Malignant phyllodes tumor of the breast with hypoglycemia: Report of a case. Jpn J Clin Oncol. 1998;28(4):276-80. PMID: 9657015. https://doi.org/10.1093/jjco/28.4.276.
- Bujanda DA, Vera JCR, Suárez MAC, et al. Hypoglycemic coma secondary to big insulin-like growth factor II secretion by a giant phyllodes tumor of the breast. Breast J. 2007;13(2):189-91. PMID: 17319862. https://doi.org/10.1111/j.1524-4741.2007.00398.x.
- Hino N, Nakagawa Y, Ikushima Y, Yoshida M, Tsuyuguchi M. A case of a giant phyllodes tumor of the breast with hypoglycemia caused by high-molecular-weight insulin-like growth factor II. Breast Cancer. 2010;17(2):142-5. PMID: 19259766. https://doi.org/ 10.1007/s12282-009-0094-z.
- Renard E, Langbour-Remy C, Klein M, Le Bouc Y, Weryha G, Cuny T. Severe hypoglycemia with "Big"-IGF-2 oversecretion by a giant phyllode tumor of the breast: A rare case of non-islet cell tumorinduced hypoglycemia (NICTH). Ann Endocrinol (Paris). 2012;73(5): 488-91. PMID: 22867750. https://doi.org/10.1016/j.ando.2012.04.011.
- Agrawal S, Nair R, Malali B, Nayal B. Case of benign phyllodes tumor associated with hypoglycemia. Malays J Med Sci. 2013;20(2):67-9. PMID: 23983580. PMCID: PMC3744002.
- Pacioles T, Seth R, Orellana C, John I, Panuganty V, Dhaliwal R. Malignant phyllodes tumor of the breast presenting with hypoglycemia: A case report and literature review. Cancer Manag Res. 2014;6:467-73. PMID: 25525388. PMCID: PMC4266253. https:// doi.org/10.2147/CMAR.S71933.
- Saito Y, Suzuki Y, Inomoto C, et al. A case of giant borderline phyllodes tumor of the breast associated with hypoglycemia. Tokai J Exp Clin Med. 2016;41(3):118-22. PMID: 27628602.
- Hikichi M, Kiriyama Y, Hayashi T, et al. A hypoglycemia-inducing giant borderline phyllodes tumor secreting high-molecular-weight insulin-like growth factor II: Immunohistochemistry and a western blot analysis. Intern Med. 2018;57(2):237-41. PMID: 29021486. PMCID: PMC5820043. https://doi.org/10.2169/internalmedicine.9287-17.
- Zhao J, Gao M, Ren Y, Cao S, Wang H, Ge R. A giant borderline phyllodes tumor of breast with skin ulceration leading to non-insular tumorigenic hypoglycemia: A case report and literature review. Front Endocrinol (Lausanne). 2021;12:651568. PMID: 33841338. PMCID: PMC8027481. https://doi.org/10.3389/fendo.2021.651568.
- Guillot E, Couturaud B, Reyal F, et al. Management of phyllodes breast tumors. Breast J. 2011;17(2):129-37. PMID: 21251125. https://doi.org/ 10.1111/j.1524-4741.2010.01045.x.
- Fukuda I, Hizuka N, Ishikawa Y, et al. Clinical features of insulinlike growth factor-II producing non-islet-cell tumor hypoglycemia. Growth Horm IGF Res. 2006;16(4):211-6. PMID: 16860583. https:// doi.org/10.1016/j.ghir.2006.05.003.
- Bodnar TW, Acevedo MJ, Pietropaolo M. Management of non-isletcell tumor hypoglycemia: A clinical review. J Clin Endocrinol Metab. 2014;99(3):713-22. PMID: 24423303. PMCID: PMC5393479. https://doi. org/10.1210/jc.2013-3382.
- Hizuka N, Fukuda I, Takano K, Okubo Y, Asakawa-Yasumoto K, Demura H. Serum insulin-like growth factor II in 44 patients with non-islet cell tumor hypoglycemia. Endocr J. 1998;45(Suppl): S61-5. PMID: 9790231. https://doi.org/10.1507/endocrj.45.suppl\_s61.
- Cryer PE, Axelrod L, Grossman AB, et al. Evaluation and management of adult hypoglycemic disorders: An Endocrine Society Clinical Practice Guideline. J Clin Endocrinol Metab. 2009;94(3):709-28. PMID: 19088155. https://doi.org/ 10.1210/jc.2008-1410.

Authors are required to accomplish, sign and submit scanned copies of the JAFES Author Form consisting of: (1) Authorship Certification, that authors contributed substantially to the work, that the manuscript has been read and approved by all authors, and that the requirements for authorship have been met by each author; (2) the Author Declaration, that the article represents original material that is not being considered for publication or has not been published or accepted for publication elsewhere, that the article does not infringe or violate any copyrights or intellectual property rights, and that no references have been made to predatory/suspected predatory journals; (3) the Author Contribution Disclosure, which lists the specific contributions of authors; (4) the Author Publishing Agreement which retains author copyright, grants publishing and distribution rights to JAFES, and allows JAFES to apply and enforce an Attribution-Non-Commercial Creative Commons user license; and (5) the Conversion to Visual Abstracts (\*optional for original articles only) to improve dissemination to practitioners and lay readers Authors are required to submit a scanned copy of the Ethics Review Approval of their research as well as registration in trial registries as appropriate. For manuscripts reporting data from studies involving animals, authors are required for the publication of information about patients; otherwise, appropriate ethical clearance has been obtained from the institutional review board. Articles and any other material published in the JAFES represent the work of the authors) and should not be construed to reflect the opinions of the Editors or the Publisher.