CASE REPORT



Pediatric Adrenocortical Oncocytoma presenting as **Cushing's Syndrome and Peripheral Precocious Puberty:** A Case Report and Review of Literature*

Niya Narayanan, ¹ Sadishkumar Kamalanathan, ¹ Jayaprakash Sahoo, ¹ Dukhabandhu Naik, ¹ Sambandan Kumaravel, ² Rajesh Nachiappa Ganesh ³

 $^1Department\ of\ Endocrinology,\ Jawaharlal\ Institute\ of\ Postgraduate\ Medical\ Education\ and\ Research,\ Puducherry,\ India$ ²Department of Pediatric Surgery, Jawaharlal Institute of Postgraduate Medical Education and Research, Puducherry, India ³Department of Pathology, Jawaharlal Institute of Postgraduate Medical Education and Research, Puducherry, India

Abstract

Oncocytic adrenocortical tumours (OATs) or oncocytomas are extremely rare and are usually benign and nonfunctional. We report the case of a 4-year-old male with a right-sided, functional oncocytic adrenocortical adenoma, who presented with precocious puberty and Cushing's syndrome. After work-up, the patient underwent laparoscopic adrenalectomy. The excised adrenal mass weighed 21 g and measured 3.5 cm in maximum dimension. Histological examination demonstrated no features suggestive of aggressive biological behaviour. The patient had no features of recurrent or metastatic disease and had prepubertal testosterone levels with suppressed hypothalamic-pituitary-adrenal axis twelve months after the surgery. A discussion of this case and a review of the literature on functional OATs in the pediatric population are presented.

Key words: adrenal oncocytoma, functioning adrenal adenoma, pediatric adrenal tumours

INTRODUCTION

Oncocytic adrenocortical tumours (OATs) or neoplasms are extremely rare. Most of the cases are nonfunctional and benign, predominantly affecting middle-aged women. About 183 cases have been reported globally according to a systematic review by Costanzo et al., with most patients in the age group of 40 to 60 years.^{1,2} In the pediatric age group, only 9 cases have been reported so far.

CASE

A 4-year-old male presented with penile enlargement, deepening of voice and excessive body hair growth for over six months. He had recently gained 6 kg in over 6 months with no evidence of growth spurt. The mother also noticed the patient's excess body odour, aggressive behaviour and irritability.

On physical examination, he had Cushingoid facies and prehypertensive blood pressure (BP) at 108/70 (50th percentile for age and height, 95 mm Hg for systolic BP and 51 mm Hg for diastolic BP). His weight was in the 75th percentile for age, while his height was in the 10th percentile of the combined Indian Academy of Pediatrics (2015) and WHO (2006) height chart for boys 0 to 18 years. His mid-parental height corresponded to the 10th

percentile. Examination of the external genitalia revealed a stretched penile length of 10 cm, prepubertal testes (testicular size 3 cc) and Tanner stage 3 pubic hair with no concomitant axillary or facial hair. Abdominal examination was normal, with no palpable mass. There was no history of similar clinical presentation or malignancy in the family.

Hormonal studies showed a basal cortisol level of 19.8 μg/dL (reference range 4.3 to 22.4 μg/dL) and a plasma adrenocorticotropic hormone (ACTH) level <10 pg/mL (reference range 10 to 50 pg/mL). Additional tests indicated disruption of diurnal cortisol rhythm (midnight cortisol 21.3 µg/dL) and non-suppression of cortisol after intake of dexamethasone 1 mg (19 $\mu g/dL$). Levels of total serum testosterone (231 ng/dL, reference range for age <20 ng/ dL), and dehydroepiandrosterone sulfate (DHEAS) (1261 μg/dL, reference rage 32 to 276 μg/dL) were also elevated. Serum follicle-stimulating hormone (FSH) (0.37 mIU/ mL) and luteinising hormone (LH) (<0.07 mIU/mL) were normal and below detection limit, respectively.

The patient's bone age by Tanner Whitehouse III method was advanced by three years compared to his chronological age. Contrast-enhanced computerized tomography (CECT) of the abdomen revealed a 3.3 cm \times 3.0 cm \times 3.7 cm heterogeneously enhancing mass lesion with a baseline density of 43 HU in the right suprarenal region arising

ISSN 0857-1074 (Print) | eISSN 2308-118x (Online) Printed in the Philippines Copyright © 2021 by Narayanan et al. Received: May 2, 2021. Accepted: September 10, 2021. Published online first: October 6, 2021. https://doi.org/10.15605/jafes.036.02.17

Corresponding author: Prof. Sadishkumar Kamalanathan, MD, DM Deparment of Endocrinology, Jawaharlal Institute of Postgraduate Medical Education and Research, JIPMER Campus Road, Dhanvantri Nagar

Puducherry, 605006, India Tel. No.: +919629528518 E-mail: sadishkk@gmail.com

ORCiD: https://orcid.org/0000-0002-2371-0625

* This report was presented as a poster at ESICON 2019, the Annual Conference of Endocrine Society of India at Nagpur, Maharashtra, India on 23rd November 2019.

www.asean-endocrinejournal.org 205

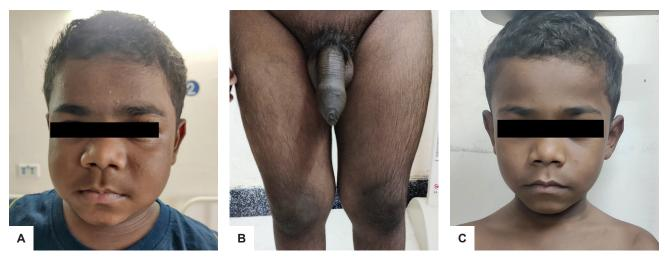

Figure 1. Clinical presentation of the patient showing facial fullness and plethora **(A)**, enlarged penile shaft and appearance of pubic hair **(B)**. There was a decrease in facial fullness and plethora three months postoperatively **(C)**.

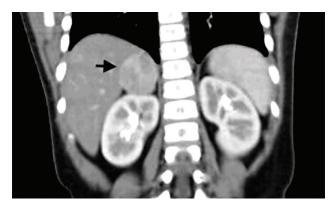

Figure 2. Computed tomography scan of the abdomen in coronal view showed a solid, rounded, well-defined tumour in the right adrenal gland.

from the medial limb of the right adrenal gland. The lesion was confined to the adrenal gland with no evidence of local invasion or enlarged abdominal lymph nodes.

The patient underwent right laparoscopic adrenalectomy with removal of a well-defined mass weighing 21 g and measuring 3.5 cm in maximum dimension. Gross examination showed a well-circumscribed tumour without any breach in the capsule. Histopathologic examination of the tumour revealed cords, trabeculae and sheets of tumour cells, which were round to polygonal with minimal nuclear pleiomorphism, central nuclei, prominent nucleoli and abundant eosinophilic cytoplasm. Majority of the tumour cells exhibited oncocytic morphology. Mitosis count was 3/50 high power field with no evidence of atypical mitosis. Meticulous examination revealed no evidence of capsular invasion, vascular invasion, necrosis or extra-adrenal extension of the tumour. On immunohistochemistry, the tumour cells were positive for inhibin and negative for S-100, melan-A and chromogranin. The MIB-1 proliferation index was 5%. According to the Lin-Weiss-Bisceglia (LWB) criteria, the tumour did not fulfill any of the major or minor criteria for malignancy; therefore, a diagnosis of oncocytic adrenocortical adenoma was made.3

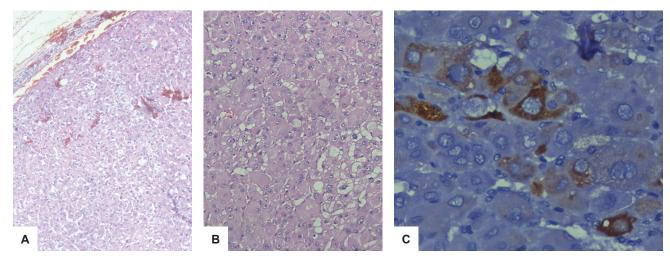

Figure 3. Histopathologic examination showed an capsulated tumour with cells exhibiting abundant granular eosinophilic cytoplasm arranged in cords and trabecular pattern (H&E, 100x) **(A)**. Abundant oncocytic cytoplasm and vesicular nuclei with minimal nuclear pleomorphism and prominent nucleoli were noted. Mitoses are inconspicuous (H&E, 200x) **(B)**. Immunohistochemical examination using diaminobenzidine staining (400x) with DAKO monoclonal antibody showing focal strong expression of inhibin in tumour cells **(C)**.

Table 1. Clinicopathologic characteristics of functional oncocytic adrenocortical tumours in pediatric patients										
Pt	Case	Country	Age, year/ Gender	Clinical Presentation	Main Hormone	Tumour Location, Size (cm)	Year	Follow up, Outcome	Hormonal Status on Follow-up	LWB
1	Gumy-Pause et al	Switzerland	12/F	Acne, abdominal pain	A4, TT	L, 5	2008	18 months Remission	Normal	Benign
2	Tahar et al	Tunisia	6/F	Pseudo PP	E2	R, 3.5	2008	12 months Remission	Normal	Benign
3	Lim et al	Korea	14/F	Virilization	DHEAS, TT	R, 17.5	2010	2 weeks Remission	Normal	Borderline
4	Subbiah et al	India	3.5/F	Premature pubarche, Virilization	DHEAS, TT, Cortisol	R, 2.5	2012	1 month Remission	TT DHEAS: normal Cortisol: NA	Benign
5	Sharma et al	India	16/F	Virilization	DHEAS, TT	R, 11.6	2012	3 months Remission	NA	NA
6	Pereira et al	Portugal	5.8/F	Pseudo PP, Cushing's	Cortisol	L, 4.5	2014	64 months Remission	NA	Benign
7	Kawahara et al	Japan	11/F	Fever, Weight loss	IL6	L, 4.5	2014	48 months Remission	Normal	NA
8	Yordanova et al	Bulgaria	9/F	Virilization	A4, TT	L, 2.2	2015	11 months Remission	Normal	Benign
9	Badi et al	Saudi Arabia	5/M	Pseudo PP, Cushing's	Cortisol, TT	R, 3	2018	28 months Remission	TT, cortisol: normal	Benign
10	Our case	India	4/M	Pseudo PP, Cushing's	Cortisol, TT, DHEAS	R, 3.5	2020	12 months Remission	TT: normal on Hydrocortisone	Benign

A4, androstenedione; DHEAS, dehydroepiandrosterone sulfate; E2, estradiol; F, female; IL-6, interleukin-6; L, left; LWB, Lin-Weiss-Bisceglia criteria; M, male; NA, not available; PP, precocious puberty; R, right; TT, total testosterone

The postoperative clinical course was uneventful. The patient was started on hydrocortisone supplementation, which was tapered rapidly to a replacement dose of 7.5 mg given in two divided doses. Serum testosterone levels normalised two weeks post-surgery. On the follow-up visit three months after surgery, the patient had remission of Cushingoid features with no further progression of pubertal development. Regular follow-up was planned.

During his last visit, one year after surgery, he had prepubertal testosterone levels with suppressed hypothalamicpituitary-adrenal axis. Hydrocortisone replacement (7.5 mg) was continued. There was no further progression of puberty. CECT of the abdomen was negative for local remission.

DISCUSSION

OATs are a rare subtype that represents approximately 10% of adrenocortical tumours.² As defined by Bisceglia et al., these neoplasms are made up of at least 50% oncocytic cells and can be either pure (>90%) or mixed (50 to 90% oncocytic cells) variant.³ The spectrum of these tumours includes benign adenomas/oncocytomas, oncocytic carcinomas and oncocytic neoplasms of uncertain malignant potential.⁴ Since the first account of OAT in 1986 by Kakimoto et al., 183 cases have been reported.^{1,5} Most of these tumours were detected incidentally, with 20% of them demonstrating evidence of malignancy.¹ Approximately 10 to 20% of the OATs were functional; majority were non-functional.²

OATs predominantly affect adults, with a mean age at diagnosis of 46 years and a female preponderance by a ratio of 1.8:1.⁶ Adrenocortical tumours are particularly rare in children and account for less than 0.2% of all pediatric neoplasms. Nine cases of OATs in the pediatric age population were previously reported.⁷⁻¹⁵ All the patients except one were females, with ages between 3.5 and 16 years.¹⁵ Most tumours involved the right adrenal gland, with sizes ranging from 2.5 to 17.5 cm. Six of the cases were diagnosed as adrenocortical adenoma (oncocytoma)

on histopathology, while one case was labeled as borderline tumour according to the LWB classification.³ All these tumours were functional with variable clinical presentations. Four females presented with virilization. Three patients (two females and one male) presented with precocious puberty; two co-presented with Cushing's syndrome. Our case also had similar clinical presentation. All four patients who presented with Cushing's syndrome were younger. Other major presenting symptoms included fatigue, headache, abdominal pain and palpable abdominal mass. Kawahara et al., described a case of interleukin-6producing oncocytic adrenocortical adenoma in an 11-yearold female, who presented with persistent fever and weight loss.¹³ Clinicopathological data of reported cases of OATs in the pediatric population including our patient are summarized in Table 1.

OATs are usually large, rounded, encapsulated and well-circumscribed, with an average diameter of 8 cm (2 to 20 cm). Microscopically, the tumour cells are highly eosinophilic, granular and arranged in solid, trabecular, tubular or papillary patterns. Electron microscopic studies of these tumours have shown the cytoplasm of oncocytes to be rich in mitochondria. The immune profile shows diffuse positivity for vimentin, melan-A, synaptophysin and alpha-inhibin.² Wiess score, used for categorizing adrenal tumours, overestimates the potential malignancy risk owing to parameters that are intrinsic to oncocytic cells, such as eosinophilic character, high nuclear grade and diffuse architecture. Hence, the World Health Organization in 2017 recommended the LWB score for categorizing OATs.⁴

Imaging studies such as computerized tomography or magnetic resonance imaging are not useful to differentiate between benign and malignant oncocytic neoplasms. Surgical excision is the definite treatment for both large and functional tumours. Recent advances in laparoscopic techniques have made the application of minimally invasive procedures possible even in the presence of a large adrenal mass. The biological behaviour of OATs differs

from other benign adrenal cortical tumours and carries a better prognosis. Patients with malignant OATs had a median overall survival of 58 months, which is different compared to patients with non-oncocytic adrenocortical carcinoma (31.9 months).⁶

Our patient did not satisfy any of the criteria for high risk stratification and was then classified as having adrenal oncocytic adenoma. Surgical resection of functional OAT normalizes the serum hormonal levels and results in resolution of hormonal overproduction-related clinical symptoms and signs. None of the reported cases of functional OATs, including our patient, had recurrence of disease during the follow-up period ranging from two weeks to 64 months. Seven of the cases had normal hormonal levels appropriate for age and sex at followup. None of the cases developed central precocious puberty during follow-up. There are no guidelines for the follow-up of patients with OATs. Considering the possible risk of adrenocortical carcinoma, meticulous follow-up is planned for our patient with hormonal and imaging investigations.

CONCLUSION

OATs are extremely rare in childhood and adolescence. Most pediatric OATs are benign and functional, occurring predominantly in females, with excellent clinical outcomes. In children with adrenal mass and associated features of either virilisation or precocious puberty or Cushing's syndrome, OATs should be considered.

Learning points

- Oncocytic adrenocortical tumours (OATs) are rare, consisting mostly of benign and functional adrenal tumours in the pediatric population.
- Clinical, biochemical and radiological investigation cannot differentiate benign oncocytic adenomas from carcinomas, mandating adrenalectomy in most of the cases for histopathological confirmation and definitive treatment of functional tumours.
- The prognosis of patients with OATs is good when compared to conventional adrenocortical carcinoma, with an excellent rate of remission and higher overall survival.

Ethical Considerations

Patient consent was obtained before submission of the manuscript.

Statement of Authorship

All authors certified fulfillment of ICMJE authorship criteria.

Author Disclosure

The authors declared no conflict of interest.

Funding Source

None.

References

- Costanzo PR, Paissan AL, Knoblovits P. Functional plurihormonal adrenal oncocytoma: Case report and literature review. Clin Case Rep. 2017;6(1):37-44. PMID: 29375834. PMCID: PMC5771899. https://doi.org/10.1002/ccr3.1279.
- Mearini L, Del Sordo R, Costantini E, Nunzi E, Porena M. Adrenal oncocytic neoplasm: A systematic review. Urol Int. 2013;91(2):125-33. PMID: 23147196. https://doi.org/10.1159/000345141.
- Bisceglia M, Ben-Dor D, Pasquinelli G. Oncocytic adrenocortical tumors. Pathol Case Rev. 2005;10(5):228-42. https://doi.org/10.1097/01. pcr.0000175102.22075.54.
- Renaudin K, Smati S, Wargny M, et al. Clinicopathological description of 43 oncocytic adrenocortical tumors: Importance of Ki-67 in histoprognostic evaluation. Mod Pathol. 2018;31(11): 1708–16. PMID: 29921900. https://doi.org/10.1038/s41379-018-0077-8.
- Kakimoto S, Yushita Y, Sanefuji T, et al. Non-hormonal adrenocortical adenoma with oncocytoma-like appearances. Hinyokika Kiyo. 1986; 32(5):757-63. PMID: 3751804.
- Wong DD, Spagnolo DV, Bisceglia M, Havlat M, McCallum D, Platten MA. Oncocytic adrenocortical neoplasms—A clinicopathologic study of 13 new cases emphasizing the importance of their recognition. Hum Pathol. 2011;42(4):489-99. PMID: 21237489. https://doi.org/ 10.1016/j.humpath.2010.08.010.
- Gumy-Pause F, Bongiovanni M, Wildhaber B, Jenkins JJ, Chardot C, Ozsahin H. Adrenocortical oncocytoma in a child. Pediatr Blood Cancer. 2008;50(3):718-21. PMID: 17091483. https://doi.org/10.1002/pbc.21090.
- Tahar GT, Nejib KN, Sadok SS, Rachid LM. Adrenocortical oncocytoma: A case report and review of literature. J Pediatr Surg. 2008;43(5):E1-3. PMID: 18485928. https://doi.org/10.1016/j.jpedsurg.2007.12.067.
- Lim Y-J, Lee S-M, Shin J-H, Koh H-C, Lee Y-H. Virilizing adrenocortical oncocytoma in a child: A case report. J Korean Med Sci. 2010;25(7):1077-9. PMID: 20592902. PMCID: PMC2890887. https://doi.org/10.3346/ ikms.2010.25.7.1077.
- Subbiah S, Nahar U, Samujh R, Bhansali A. Heterosexual precocity: Rare manifestation of virilizing adrenocortical oncocytoma. Ann Saudi Med. 2013;33(3):294-7. PMID: 23793435. PMCID: PMC6078526. https://doi.org/10.5144/0256-4947.2013.294.
- Sharma D, Sharma S, Jhobta A, Sood RG. Virilizing adrenal oncocytoma. J Clin Imaging Sci. 2012;2:76. PMID: 23393632. PMCID: PMC3551489. https://doi.org/10.4103/2156-7514.104309.
- Pereira BD, Rios ES, Cabrera RA, Portugal J, Raimundo L. Adrenocortical oncocytoma presenting as Cushing's syndrome: An additional report of a paediatric case. Endocr Pathol. 2014;25(4): 397-403. PMID: 25077961. https://doi.org/10.1007/s12022-014-9325-8.
- Kawahara Y, Morimoto A, Onoue A, Kashii Y, Fukushima N, Gunji Y. Persistent fever and weight loss due to an interleukin-6-producing adrenocortical oncocytoma in a girl—Review of the literature. Eur J Pediatr. 2014;173(8):1107-10. PMID: 24610396. https://doi.org/10.1007/ s00431-014-2292-8.
- Yordanova G, Iotova V, Kalchev K, et al. Virilizing adrenal oncocytoma in a 9-year-old girl: Rare neoplasm with an intriguing postoperative course. J Pediatr Endocrinol Metab. 2014;28(5-6):685-90. PMID: 25514324. https://doi.org/10.1515/jpem-2014-0308.
- Al Badi MK, Al-Alwan I, Al-Dubayee M, et al. Testosterone- and cortisol-secreting oncocytic adrenocortical adenoma in the pediatric age-group. Pediatr Dev Pathol. 2018;21(6):568–73. PMID: 29426273. https://doi.org/10.1177/1093526617753045.

Authors are required to accomplish, sign and submit scanned copies of the JAFES Author Form consisting of: (1) Authorship Certification, that authors contributed substantially to the work, that the manuscript has been read and approved by all authors, and that the requirements for authorship have been met by each author; (2) the Author Declaration, that the article represents original material that is not being considered for publication or has not been published or accepted for publication elsewhere, that the article does not infringe or violate any copyrights or intellectual property rights, and that no references have been made to predatory/suspected predatory journals; (3) the Author Contribution Disclosure, which lists the specific contributions of authors; (4) the Author Publishing Agreement which retains author copyright, grants publishing and distribution rights to JAFES, and allows JAFES to apply and enforce an Attribution-Non-Commercial Creative Commons user license; and (5) the Conversion to Visual Abstracts (*optional for original articles only) to improve dissemination to practitioners and lay readers Authors are also required to accomplish, sign, and submit the signed ICMJE form for Disclosure of Potential Conflicts of Interest. For original articles, authors are required to submit a scanned copy of the Ethics Review Approval of their research as well as registration in trial registries as appropriate. For manuscripts reporting data from studies involving animals, authors are required to submit a scanned copy of the Institutional Animal Care and Use Committee approval. For Case Reports or Series, and Images in Endocrinology, consent forms, are required for the publication of information about patients; otherwise, appropriate ethical clearance has been obtained from the institutional review board. Articles and any other material published in the JAFES represent the work of the author(s) and should not be construed to reflect the opinions of the Editors or the Publisher.