CASE REPORT



Torsion of the Wandering Spleen and Pancreatic Tail Precipitating Diabetic Ketoacidosis in a Patient with Prader Willi Syndrome: A Case Report

Loh Wann Jia,¹ Chan Weng Hoong,² Tham Kwang Wei¹

¹Department of Endocrinology, Singapore General Hospital ²Department of General Surgery, Singapore General Hospital

Abstract

Prader Willi Syndrome (PWS) includes complex endocrinological issues because of the hypothalamic and pituitary dysfunction which include obesity and diabetes, as well as behavioural issues. Other important aspects of PWS, such as hepatosplenomegaly are sometimes neglected. We present a case of diabetic ketoacidosis precipitated by torsion of a wandering spleen in a 22-year-old woman with PWS and type 2 diabetes mellitus. The pancreatic tail was involved in the torsion leading to hyperamylasaemia and pancreatitis. The splenic torsion and pancreatitis were initially treated conservatively with resolution of symptoms. A year later, she had another 2 episodes of severe abdominal pain due to worsening splenic torsion which subsided with conservative management. She subsequently underwent an elective splenectomy which revealed an enlarged and wandering spleen, with 720 degrees torsion of the long splenic pedicle.

Key words: Prader-Willi syndrome, spleen torsion, wandering spleen and diabetic ketoacidosis

INTRODUCTION

Prader-Willi syndrome (PWS) is a genetic disorder due to lack of expression of genes on the paternally inherited chromosome 15q11.2-q13. The prevalence of PWS is about 1 in 25,000 live births. The endocrine issues associated with PWS are extensive because of the hypothalamic and pituitary dysfunction which includes obesity, diabetes, adrenal insufficiency, growth hormone deficiency and hypothyroidism. Type 2 diabetes mellitus (T2DM) occurs in 25% of adults with PWS with mean onset age of 20 years, and a mean BMI of 27 kg/m². 2.3

In the early stages of diabetic ketoacidosis (DKA), the cause of abdominal pain can be difficult to establish. Routine computed tomography (CT) scan for every DKA would lead to over-investigation. This is because diffuse abdominal pain occurs in more than 50% of patients with DKA⁴ and resolves with appropriate DKA treatment. However, a persistent abdominal pain warrants further investigation. Wandering spleen is a rare disorder due to absence or weakness of the ligaments holding the spleen in the normal position. We present an interesting case of torsion of wandering spleen in a PWS patient. A search of PUBMED and other search engines were done and to our knowledge, this has not been reported in literature before.

CASE

A 22-year-old Chinese female, with a known history of PWS and T2DM presented to the emergency room with fever (Tmax 40.2°C), and 3-day history of sore throat, dry cough and coryza. She also had diffuse abdominal pain, diarrhea and decreased appetite for 3 days. During this period, her father noticed she had increased thirst with polyuria. On the day of admission, she was weak and breathless. There was no dysuria, weight loss or chest pain. Further history revealed that she was not compliant with her oral diabetic medications since her mother passed away a year ago.

At birth, she was cyanotic and hypotonic. In her infancy, she had difficulty feeding and required temporary nasogastric tube feeding. Around the age of 4-5 years old, she had increased appetite. This progressed to hyperphagia and obesity a few years later. She had delayed language, milestones, delayed motor development and reduced intellectual abilities. At age 18, she had impaired fasting glucose and was started on metformin. A year later, she was diagnosed with mild T2DM that was well-controlled with HbA1c of 5.9-6.3% on metformin. Her mother passed away from cancer a year ago and she became non-compliant with her food intake

eISSN 2308-118x Printed in the Philippines Copyright © 2016 by the JAFES Received: October 7, 2015. Accepted: January 30, 2016. http://dx.doi.org/10.15605/jafes.031.01.08 Corresponding author: Loh Wann Jia, MBBS, BSC(Hons), MRCP Endocrine Registrar Department of Endocrinology, Singapore General Hospital,

Academia, 20, College Road, Singapore 169856

Tel. No.: +65-65767858 Fax No.: +65 63266042

 $E\hbox{-}mail: loh.wann.jia@singhealth.com.sg$

Vol. 31 No. 1 May 2016 www.asean-endocrinejournal.org 45

and reduced her exercise. Eight months ago, her HbA1c deteriorated to 12.4% and she gained 5 kg. Her diabetic medications were changed to extended-release Metformin 1500 mg daily and Gliclazide modified-release 60 mg daily. Her other medical issues included dyslipidaemia and primary hypothyroidism from Hashimoto's thyroiditis, non-alcoholic fatty liver disease and irregular menses since puberty at 13 years old.

There was no significant family history of diabetes or PWS. Her father and paternal grandmother had hyperlipidaemia. This hospital admission was 10 months after her mother's death. Her height was 1.46 m and weight 64 kg, BMI 30 kg/m². She had typical facial features of Prader-Willi syndrome with rounded faces, narrow bifrontal diameter, almond-shaped eyes, small mouth with thin upper lip, small hands and feet.

On admission, she was hypotensive (BP of 85/41 mm Hg), tachycardic (heart rate 140 bpm), tachypneic (respiratory rate 34 breaths per min) with a pulse oxygen saturation (SpO2) of 99% at 2L O2/min and febrile at 38.6°C. She was lethargic but was able to recognise her family members. She was severely dehydrated with dry mucous membrane and haemodynamic instability. She had generalised abdominal pain and a large palpable mass in the left upper quadrant (splenomegaly). Her lungs were clear on auscultation.

Capillary blood glucose was "High." Urine dipstick was positive with glucose and 3+ ketones. Venous blood gas confirmed metabolic acidosis (Table 1). She was diagnosed with DKA and treated with prompt hydration and intravenous insulin infusion. She received 3 litres of normal saline within the first 2 hours which resulted in normalisation of her blood pressure and heart rate. She received another 3 litres of intravenous fluids over the next 24 hours. She was given an initial intravenous bolus dose of 0.1unit/kg of regular insulin followed by 0.1 unit/kg/hour of insulin. The insulin rate was subsequently titrated according to the capillary glucose. Antibiotics were initiated for suspected sepsis but further tests showed that there was no evidence of sepsis. Insulin autoantibodies of anti-islet cell and GAD were negative.

At the point of examination, her abdominal pain had improved and therefore the decision was to monitor her symptoms. Overnight, the ketonaemia resolved and capillary glucose was subsequently maintained at 6.3-11.3 mmol/L the following day (Figure 1).

Despite resolution of DKA, she continued to have intermittent diffuse abdominal pain. Her abdomen was soft on examination. Although abdominal pain is common in DKA, the recurrence of her pain was suspicious for underlying abdominal pathology. Serum amylase and lipase were elevated at 358 U/L (38-149) and >600 units respectively. Her haemoglobin and platelets dropped. An urgent CT scan of the abdomen and pelvis was performed

Table 1. The initial blood and urine tests done on admission

lest	Patient's Result	Reference Range
Full blood count		
Haemoglobin	13.5	12-16 g/dl
Total white cell count	12.15	4-10 x 10(9)/L
Neutrophil count	9.24 with left shift	2-7.5 x 10(9)/L
Platelet count	208	140-440 x 10 (9)/L
Biochemistry		
Sodium	148	136-146mmol/L
Potassium	5	3.6-5 mmol/L
Chloride	107	100-107 mmol/L
Bicarbonate	7.6	19.0-29.0mmol/L
Glucose	51.6	3.9 - 11 mmolL
Urea	23.6	2.7 - 6.9 mmol/l
Creatinine	118	37-75 umol/l
Corrected Calcium	2.18	2.09 - 2.46mmol/l
Phosphate	0.72	0.94 - 1.5 mmol/l
Serum ketones	>6	0.0-0.6mmol/L
Liver function		
Total protein	56	68-86 g/L
Albumin	30	40-51 g/L
Bilirubin	5	7-32 umol/L
Alkaline Phosphatase	105	39 - 99 U/L
ALT	36	6 – 66 U/L
AST	137	1 – 42 U/L
Thyroid function test		
Free T4	10.3	8.8 - 14.4 pmol/L
TSH	1.19	0.65 - 3.7 mU/L
Venous Blood Gas		
pН	7.305	
Base Excess	-13.4	mmol/l
pCO2	32	mmHg

and showed torsion of the enlarged spleen involving the pancreatic tail with moderate amount of free fluid in the abdomen. The splenic torsion caused the anaemia, thrombocytopenia⁵ and pancreatitis. The underlying reason for the spontaneous splenic torsion was a wandering spleen.

The wandering spleen is due to absence of ligaments to hold the spleen in its normal anatomical position and thus at high risk of splenic torsion, infarction and rupture.⁶ An urgent surgical opinion was requested as splenic torsion usually requires splenectomy. Serial abdominal examination found that her abdominal pain was improving, and she was haemodynamically stable and thus, the decision was made for conservative management.

The major cause of DKA in this patient with PWS was precipitated by splenic torsion with acute pancreatitis. Her lifestyle changes and poor compliance to medication also contributed to her worsening diabetic control. Her HbA1c this admission was 13.1% which reflected a poor glucose control for the past 3 months. This was not surprising as her mother's absence caused emotional breakdown leading to uncontrolled hyperphagia and excessive weight gain. She was discharged well.

Outcome and Follow up

A year later, she had another 2 episodes of severe abdominal pain due to worsening splenic torsion which subsided with conservative management. Initially the patient's father was not agreeable for an elective splenectomy; however he subsequently changed his mind in view of the repeated abdominal pain attacks. She underwent an elective splenectomy which found a wandering enlarged spleen with long splenic pedicle that had torsion of 720 degrees. Prior to the splenectomy, she received Haemophilus type B, Pneumococcal and Meningococcal vaccinations. She was given aspirin for post-splenectomy thrombocytosis.

DISCUSSION

Patients with PWS have increased mortality rate which is mainly due to obesity-related diseases.⁷ Thus, a review by Emerick and Vogt recommended that screening for diabetes, hyperlipidaemia and hepatic steatosis in PWS be done in similar way as for an obese patient.² Diabetic ketoacidosis (DKA) in T2DM is increasingly seen, with

about 30% in United States⁸ whereas 50-64% of DKA patients are made up of T2DM in China.⁹⁻¹⁰ DKA can occur in T2DM with PWS,¹¹ but is rarely reported in literature.

The pathophysiology of DKA is the same in PWS and non-PWS. It occurs in absolute or relative deficiency of insulin with excess counter-regulatory hormones causing hyperglycaemia and exaggerated lipolysis with ketone production. Glucotoxicity from chronic hyperglycaemia and lipotoxicity from chronically raised plasma free fatty acids in obesity impair insulin action and secretion. ¹² The recovery phase of the beta cell function requires resolution of glucotoxicity and lipotoxicity, with possibility of weaning off insulin. Treatment of the factors that precipitated the DKA is important, and in this case, a splenic torsion from a wandering spleen.

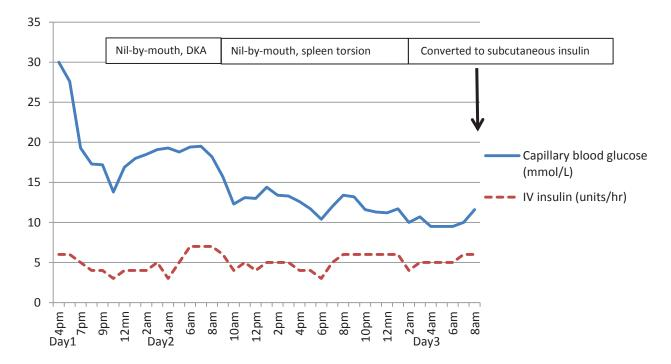

Figure 1. Capillary glucose trend with intravenous insulin therapy over 1st 40 hours.

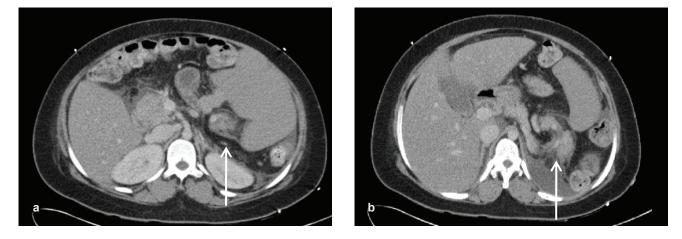

Figure 2. Torsion of patient's wandering enlarged spleen, with "whirling' of spleen (white arrow in picture a) and involving the pancreatic tail (white arrow in picture b).

A wandering spleen is a rare disorder with the incidence in a general population of less than 0.2%.13 A wandering spleen can be congenital or acquired. The congenital cause is due to absence or weakness of ligaments holding the spleen. In these cases, the spleen is held by a vascular pedicle instead of ligaments. The blood vessels in the vascular pedicle can be blocked leading to ischaemia and infarction of the spleen. Acquired wandering spleen is due to weakness of the ligaments such as in pregnancy¹⁴ and abdominal wall laxity. Usually, this is found in males under 10 years old, or females at 20-40 years old when they present with splenic torsion.^{6,15} A wandering spleen presents in a variety of manner from asymptomatic to an acute abdomen.16 The complications associated with a wandering spleen include gastric obstruction, spleen infarction and recurrent pancreatitis.¹⁷ A wandering spleen is associated with splenomegaly. The classic "whirl" appearance represents the twisted splenic pedicle signifying a torted spleen.¹⁸ In this case, the pancreatic tail was involved because it was entrapped in the twisted splenorenal ligament during spleen torsion. This led to acute pancreatitis possibly because of pancreatic ischaemia or folding of the main pancreatic duct. 19,20

Despite increased risk of hepatosplenomegaly in Prader-Willi syndrome, a wandering spleen was not previously reported. It is not clear in this case whether the wandering spleen was congenital or acquired. Our patient with PWS has ligament laxity²¹ which may have contributed to her wandering spleen. Splenectomy is performed in most cases especially in the setting of torsion, infarction or acute abdomen.^{13,16} Splenopexy can be considered if there is no evidence of infarction, thrombosis or hypersplenism.¹⁶

Hyperamylasemia is also seen commonly in DKA but is non-specific. ²² Lipase levels may be more helpful. A retrospective review showed that patients with DKA and abdominal pain with lipase levels >400 units were at increased risk of underlying abdominal pathology. ²³ In this case, her amylase was raised at >600 units. Therefore, significantly raised levels of lipase and amylase are helpful pointers to do further abdominal imaging in a patient with DKA.

Conclusion

Splenic torsion should be considered as a differential diagnosis in a patient with PWS presenting with abdominal pain. In this case, the torsion of the wandering spleen and accompanying pancreatitis precipitated the DKA.

Ethical Consideration

Written informed consent was obtained from the parent of the patient for publication of this case report and accompanying images.

Statement of Authorship

All authors have given approval to the final version submitted.

Author Disclosure

All the authors declared no conflicts of interest.

Funding Source

None.

References

- Deal CL, Tony M, Höybye C, Allen DB, Tauber M, Christiansen JS. Growth Hormone Research Society workshop summary: Consensus guidelines for recombinant human growth hormone therapy in Prader-Willi syndrome. J Clin Endocrinol Metab. 2013;98(6):E1072-87. http://dx.doi.org/10.1210/jc.2012-3888.
- Emerick JE, Vogt KS. Endocrine manifestations and management of Prader-Willi syndrome. Intl J Pediatr Endocrinol. 2013;2013(1):14. http://dx.doi.org/10.1186/1687-9856-2013-14.
- Butler JV, Whittington JE, Holland AJ, Boer H, Clarke D, Webb T. Prevalence of, and risk factors for, physical ill-health in people with Prader-Willi syndrome: A population-based study. Dev Med Child Neurol. 2002;44(4):248-55.
- Matz R. Hypothermia in diabetic acidosis. Hormones. 1972;3(1):36-41. http://dx.doi.org/10.1159/000178256.
- Schnier LM. A case of splenic torsion with progressive anemia and thrombocytopenia. Can Vet J. 2010;51(5):527-9.
- Lam Y, Yuen KKY, Chong LC. Acute torsion of a wandering spleen. Hong Kong Med J. 2012;18(2):160-2.
- Greenswag LR. Adults with Prader-Willi syndrome: A survey of 232 cases. Dev Med Child Neurol. 1987;29(2):145-52. http://dx.doi.org/10.1111/j.1469-8749.1987.tb02129.x.
- Kitabchi AE, Umpierrez GE, Miles JM, Fisher JN. Hyperglycemic crises in adult patients with diabetes. Diabetes Care. 2009;32(7):1335-43. http://dx.doi.org/10.2337/dc09-9032.
- Tan H, Zhou Y, Yu Y. Characteristics of diabetic ketoacidosis in Chinese adults and adolescents - A teaching hospital-based analysis. Diabetes Res Clin Pract. 2012;97(2):306-12. http://dx.doi.org/ 10.1016/j.diabres.2012.05.004.
- Yan SH, Sheu WHH, Song YM, Tseng LN. The occurrence of diabetic ketoacidosis in adults. Intern Med. 2000;39(1):10-4. http://dx.doi.org/10.2169/internalmedicine.39.10.
- Yigit S, Estrada E, Bucci K, Hyams J, Rosengren S. Diabetic ketoacidosis secondary to growth hormone treatment in a boy with Prader-Willi syndrome and steatohepatitis. J Pediatr Endocrinol Metab. 2004;17(3):361-4. http://dx.doi.org/10.1515/JPEM.200.17.3.361.
- Prato SD. Role of glucotoxicity and lipotoxicity in the pathophysiology of type 2 diabetes mellitus and emerging treatment strategies. Diabet Med. 2009;26(12):1185-92. http://dx.doi.org/ 10.1111/j.1464-5491.2009.02847 x.
- Mackintosh CE. Re: Wandering spleen: Case report and literature review. Satyadas et al. J R Coll Edinb. 2002;47:512-514. Surgeon. 2003;1(2):123.
- Denehy T, McGrath EW, Breen JL. Splenic torsion and rupture in pregnancy. Obstet Gynecol Surv. 1988;43(3):123-31.
- Leci-Tahiri L, Tahiri A, Bajrami R, Maxhuni M. Acute abdomen due to torsion of the wandering spleen in a patient with Marfan Syndrome. World J Emerg Surg. 2013;8(1):30. http://dx.doi.org/ 10.1186/1749-7922-8-30.
- Buehner M, Baker MS. The wandering spleen. Surg Gynecol Obstet. 1992;175(4):373-87.
- Karmazyn B, Steinberg R, Gayer G, Grozovski S, Freud E, Kornreich L. Wandering spleen - the challenge of ultrasound diagnosis: Report of 7 cases. J Clin Ultrasound. 2005;33(9):433-8. http://dx.doi. org/10.1002/jcu.20165.
- Ely AB, Zissin R, Copel L, Vasserman M, Hertz M, Gottlieb P et al. The wandering spleen: CT findings and possible pitfalls in diagnosis. Clin Radiol. 2006;61(11):954-8. http://dx.doi.org/10.1016/j.crad. 2006.06.007.
- Aswani Y, Anandpara KM, Hira P. Wandering spleen with torsion causing pancreatic volvulus and associated intrathoracic gastric volvulus: An unusual triad and cause of acute abdominal pain. JOP. 2015;16(1):78-80. http://dx.doi.org/10.6092/1590-8577/2905.
- Gorsi U, Bhatia A, Gupta R, Bharathi S, Khandelwal N. Pancreatic volvulus with wandering spleen and gastric volvulus: an unusual triad for acute abdomen in a surgical emergency. Saudi J Gastroenterol. 2014;20(3):195-8.

- Cimolin V, Galli M, Grugni G, Vismara L, Albertini G, Rigoldi C et al. Gait patterns in Prader-Willi and Down syndrome patients. J Neuroeng Rehabil. 2010;7:28. http://dx.doi.org/10.1186/1743-0003-7-28.
- Yadav D, Nair S, Norkus EP, Pitchumoni CS. Nonspecific hyperamylasemia and hyperlipasemia in diabetic ketoacidosis: Incidence and correlation with biochemical abnormalities. Am J Gastroenterol. 2000;95(11):3123-8. http://dx.doi.org/10.1111/j.1572-0241.2000.03279.x.
- Pant N, Kadaria D, Murillo LC, Yataco JC, Headley AS, Freire AX. Abdominal pathology in patients with diabetes ketoacidosis. Am J Med Sci. 2012;344(5):341-4. http://dx.doi.org/10.1097/MAJ. 0b013e3182648740.

Authors are required to accomplish, sign and submit scanned copies of the JAFES Author Form consisting of: (1) the Authorship Certification that the manuscript has been read and approved by all authors, and that the requirements for authorship have been met by each author, (2) the Author Declaration that the article represents original material that is not being considered for publication or has not been published or accepted for publication elsewhere, (3) the Statement of Copyright Transfer[accepted manuscripts become the permanent property of the JAFES and are licensed with an Attribution-Share Alike-Non-Commercial Creative Commons License. Articles may be shared and adapted for non-commercial purposes as long as they are properly cited], (4) the Statement of Disclosure that there are no financial or other relationships that might lead to a conflict of interest. For Original Articles involving human participants, authors are required to submit a scanned copy of the Ethics Review Approval of their research. For manuscripts reporting data from studies involving animals, authors are required to submit a scanned copy of the Institutional Animal Care and Use Committee approval. For Case Reports or Series, and Images in Endocrinology, consent forms, are required for the publication of information about patients; otherwise, authors declared that all means have been exhausted for securing such consent. Articles and any other material published in the JAFES represent the work of the author(s) and should not be construed to reflect the opinions of the Editors or the Publisher.



A new venue for publishing your original articles. Visit www.ASEAN-endocrinejournal.org for Instructions to Authors.